

Original Article

***Origanum Majoranum* Extract Modulates Gene Expression, Hepatic and Renal Changes in a Rat Model of Type 2 Diabetes**

Mohamed Mohamed Soliman^{a,b*}, Mohamed Abdo Nassan^c and Tamer Ahmed Ismail^{b,d}

^aDepartment of Biochemistry, Faculty of Veterinary Medicine, Benha University, Egypt.

^bMedical Laboratory Department, Faculty of Applied Medical Sciences, Turabah, Taif University, Saudi Arabia. ^cDepartments of Pathology and Physiology^d. Faculty of Veterinary Medicine, Zagazig University, Egypt.

Abstract

The present study was conducted to test the effect of *Origanum Majoranum* Extract (OME) of leaves on alterations induced in a model of type 2 diabetic rats. Adult male Wistar rats were fed high fat diet for 3 weeks and injected a single dose of streptozotocin (35 mg/kg) intraperitoneally to induce type 2 diabetic rats. Diabetic rats were given aqueous extract of OME in a dose of 20 mg/kg orally for 3 weeks. Changes in lipid profiles, glucose, insulin, expression of some genes related to glucose metabolism and histopathological changes in liver and kidney were examined. Administration of OME improved and normalized dyslipidemia recorded in type 2 diabetic rats together with reduction in glucose and insulin levels. OME induced up-regulation in gene expression of glucose [adiponectin and glucose transporter-2 (GLUT-2)] and lipid metabolism [lipoprotein lipase (LPL)]. Moreover, OME normalized histopathological changes occurred in liver and kidney of diabetic rats. OME decreased lipids accumulation in liver and kidney and increased regeneration of hepatic parenchyma and restored normal renal architecture with disappearance of fat droplets. In conclusion, OME improved dyslipidemia associated with type 2 diabetes through regulation of genes related to glucose and lipid metabolism.

Keywords: Dyslipidemia; Gene expression; *Origanum* extract; Hepatic and renal histopathology; Type 2 diabetes.

Introduction

Diabetes mellitus (DM) is a metabolic disease characterized by alterations in carbohydrate, protein, and lipid metabolism. It is caused either by defect in insulin action or secretion. Diabetes is mostly associated with an increased risk of coronary heart disease, stroke, hypertension, renal failure and dyslipidemia; all-cause mortality (1). The onset of hyperglycemia is often preceded

by insulin resistance that causes adverse health effects. Alterations in lipid metabolism cause an increase in mobilization of stored lipids that elevate free fatty acids in the blood. Elevation of free fatty acids is the possible cause for the decrease in muscle glucose uptake, and increase in liver glucose production, that contribute to elevated blood glucose levels (2). The metabolic syndrome is caused by the increase in plasma levels of insulin and glucose resulting in insulin resistance. The incidence of insulin resistance is increased by feeding high fat, high calorie, and low-fiber diets (3, 4). It is generally accepted that

* Corresponding author:

E-mail: mohamedsoliman8896@yahoo.com

high-fat diets alone for 3 months (5), or together for 3 weeks with medium dose of streptozotocin (6) can be used to generate a rodent model for the metabolic syndrome with insulin resistance and type 2 diabetes.

Type 2 diabetes and/or insulin resistance is a metabolic disorder characterized by high serum low density lipoprotein and blood cholesterol (dyslipidemia). Dietary factors such as continuous ingestion of high amounts of saturated fats and cholesterol are believed to be directly related to hypercholesterolemia and atherosclerosis (7). Hyperlipidemia is a major problem to many societies as well as health professionals because of the close correlation between cardiovascular diseases and lipid abnormalities (8). Adipose tissue is responsible for the secretion of variable signaling molecules called adipokines. Adipokines include free fatty acids, leptin, plasminogen activator inhibitor-1, resistin, TNF- α and adiponectin (9-14). The dysregulation of adipokines is incorporated in the incidence of obesity, type 2 diabetes, and cardiovascular diseases (15). Treatment of type 2 diabetes mellitus depends on oral hypoglycemic medications that contain peroxisome proliferator activated receptor gamma (PPAR- γ) and thiazolidinediones. These drugs induce improvement in hyperinsulinemia and dyslipidemia (16). Regular usage of many herbs has been recommended in the management of hyperlipidemia (17). Plant extracts are safer than chemical products and is more popular, since drugs of synthetic origin may have a negative impact on health state (18).

Marjoram or Oregano (*Origanum majoranum*; OM) is found all over Asia, Arabian peninsula, Africa, America and Europe (19). Oregano contains oleanolic and ursolic acids, flavonoids and hydroquinones, caffeic, rosmarinic, and lithospermic acids, tannins, and phenolic glycosides. Phenolic compounds of oregano represent 71% of the total oil. The polar phenols, thymol and carvacrol, are responsible for many of the properties of the essential oil (20-22). Its aromatic leaves are used as flavoring and other culinary purposes. The essential oil is widely used as antihyperglycemic (23), anti-inflammatory (24, 25), cytotoxic (26), antioxidant (27, 28), antifungal, antibacterial (30), antithrombin (31),

and anticarcinogenic effects (32). Nowadays, most diabetic patients prefer the traditional plant-based medicines for their primary health care (33). Therefore, in this study we first investigate the effects of the aqueous extract of *Origanum majoranum* leaves on dyslipidemia, hypoglycemia and hyperinsulinemia induced in a rat model of type 2 diabetes. Then, we show the changes in hepatic gene expression together with the histopathological findings in liver and kidney.

Experimental

Materials

Marjoram (*Origanum majoranum*) leaves were bought from Saudi Arabia markets and the plant was identified and authenticated by specialized agronomist. Qiazol reagent was from QIAGEN Inc., Valencia, CA. Oligonucleotide PCR primers were from Macrogen Company, GAsa-dong, Geumcheon-gu. Korea. Streptozotocin (STZ), was purchased from sigma Aldrich, USA. Reverse transcriptase was from SibEnzyme Ltd. Ak, Novosibirsk, Russia. Solvents and related materials were from ADWIA pharmaceutical company, Egypt.

Preparation of *Origanum majoranum* extract (OME)

The marjoram extract was prepared according to studies of Benavides *et al.* 2010 (34). In short, three hundred grams of *Origanum majoranum* leaves were minced in water, boiled in distilled water (1.5 liter) at 60 °C for 15 minutes, and then filtered to obtain the aqueous extract. The Aqueous extract was dried at 60 °C in a stove for 24 hours. After filtration, a sample was separated for determination of the solid concentration.

Experimental design

Male Wistar rats (30 rats), 6 weeks old, weighting 110-170 g, were selected randomly. Rats were exposed to 12 h/12 h day light cycle with free access to food and water. Rats were divided into 3 groups (10 rats per group). Control group was fed normal diet, and the remaining 20 rats were fed high fat diet (HFD) for 3 weeks. The HFD constitutes 15.5% protein, 38.8 % fat and 45.7% carbohydrates, by calories. Induction

of type 2 diabetes in rats was based on the protocol stated by Srinivasan and his colleagues (6) by intraperitoneal injection of medium dose of STZ (35 mg/kg BW) together with HFD. Diabetes was confirmed by hyperlipidemia, hyperglycemia and hyperinsulinemia (Table 2). Diabetic rats (n=20) were subdivided into 2 subgroups, diabetic group (n=10), Diabetic plus *Origanum* (20 mg/kg/day) for 2 weeks. Dose of *Origanum* was used based on studies of Lemhadri *et al.* (23) and Mohamed and Nassier (35). At the end of experiments, all rats were decapitated after overnight fasting and blood was collected for serum extraction. Liver, epididymal adipose tissue and kidney tissues were preserved either in Qiazol for RNA extraction and gene expression (liver and adipose tissue) or formalin for histopathology (liver and kidney).

Biochemical Measurements

Glucose, insulin, total triglycerides (TG), total cholesterol, low and very density lipoproteins (LDL, VLDL) and high density lipoproteins (HDL) were measured using commercial enzymatic and colorimetric kits. Kits were from BIODIAGNOSTIC company, Dokki, Giza, Egypt.

RNA extraction, cDNA synthesis and Semi-quantitative RT-PCR analysis

For preparation of total RNA, epididymal adipose tissue and liver (approximately 100 mg per sample) were collected from animals, flash frozen in liquid nitrogen, subsequently stored at -70 °C in 1 mL Qiazol (QIAGEN Inc., Valencia, CA). Frozen samples were homogenized using Polytron 300 D homogenizer (Brinkman Instruments, Westbury, NY). To homogenate, 0.3 mL chloroform was added. The mixtures were shaken for 30 seconds then centrifuged at 4 °C and 12,500 rpm for 15 min. The supernatant aqueous clear layer was transferred to new set of tubes, and an equal volume of isopropyl alcohol was added to the samples, shaken for 15 seconds and centrifuged at 4 °C and 12,500 rpm for 15 min. The RNA pellets were washed with 70% ethanol, briefly dried up then, dissolved in DEPC water. The prepared RNA integrity was checked by electrophoresis. RNA concentration, integrity and purity were determined spectrophotometrically

at 260 nm. For synthesis of cDNA, 1 µg of total RNA and 0.5 ng oligo dT primer in a total volume of 11 µL sterilized DEPC water was incubated in the PeX 0.5 thermal Cyclor (Thermo Electronic Corporation, Milford, Ma) at 65 °C for 10 min for denaturation. Then, 4 µL of 5X RT-buffer, 2 µL of 10 mM dNTPs and 100 U Moloney Murine Leukemia Virus (M-MuLV) Reverse Transcriptase (SibEnzyme Ltd. Ak, Novosibirsk, Russia) were added and the total volume was completed up to 20 µL by DEPC water. The mixture was then re-incubated in the thermal Cyclor at 37 °C for one hour, then at 90 °C for 10 min to inactivate enzyme. Specific primers for examined genes (Table 1) were designed using Oligo-4 computer program and were synthesized by Macrogen (Macrogen Company, GAsa-dong, Geumcheon-gu. Korea). PCR was conducted in a final volume of 25 µL consisting of 1 µL cDNA, 1 µL of 10 picomolar (pM) of each primer (forward and reverse), and 12.5 µL PCR master mix (Promega Corporation, Madison, WI) the volume was brought up to 25 using sterilized, deionized water. PCR was carried out using a PeX 0.5 thermal Cyclor with the cycle sequence at 94 °C for 5 minutes one cycle, followed by different cycles according to each gene; each cycle is consisted of denaturation at 94 °C for one minute, annealing at the specific temperature corresponding to each primer (Table 1) and extension at 72 °C for 1 minute with additional final extension at 72 °C for 5 minutes. Expression of G3PDH mRNA as a house keeping gene was examined as a reference detected by using specific primers (Table 1). PCR products were electrophorized on 1.5% agarose (Bio Basic INC. Konrad Cres, Markham Ontario) gel stained with ethidium bromide in TBE buffer (Tris-Borate-EDTA). PCR products were visualized under UV light and photographed using gel documentation system. The intensities of the bands were quantified densitometrically using ImageJ software (<http://imagej.en.softonic.com/>).

Histopathological examination

The collected specimens of liver from the sacrificed rats were fixed in 10% buffered neutral formalin solution for at least 24 hrs and then routinely processed. Paraffin sections of 5 micron thickness were prepared, stained with

Table.1. PCR conditions of variable gene expressions in adipose tissue and liver.

mRNA expression	Forward primer	Reverse primer	PCR cycles and annealing conditions
PEPCK(239 bp)	5'-TTTACTGGAAGGCATCGAT-3'	5'-TCGTAGACAAGGGGGCAC-3'	30 cycles, 52°C for 1 min
GLUT-2(330 bp)	5'-AAGGATCAAAGCCATGTTGG-3'	5'-GGAGACCTTCTGCTCAGTGG-3'	30 cycles, 55°C 1 min
LPL (269 bp)	5'-CCTGATGACGCTGATTTTGT-3'	5'-AGGCAAGCTGGTGAGGATCTG-3'	24 cycles, 60°C for 45 sec
Leptin (244bp)	5'-CCTGTGGCTTTGGTCCTATCTG-3'	5'-TATGCTTTGCTGGGGTTTTC-3'	35 cycles, 61°C for 1 min
Adiponectin (500 bp)	5'-CTCCACCCAAGGAACTTGT-3'	5'-CTGGTCCACATTTTTTCCT-3'	35 cycles, 59°C for 1 min
PPAR- (550bp)	5'-CATTTCTGCTCCACACTATGAA-3'	5'-CGGGAAGGACTTTATGTATGAG-3'	35 cycles 51°C for 1 min
GAPDH(309 bp)	5'-AGATCCACAACGGATACATT-3'	5'-TCCCTCAAGATTGTCAGCAA-3'	25 cycles, 52 °C 1 min

Hematoxylin and eosin stain (H&E) and then examined microscopically.

Statistical Analysis

Results are expressed as means $\pm$ S.E. for 5 different rats per each group. Statistical analysis was done using ANOVA and Fischer's post hoc test, with $p < 0.05$ being considered as statistically significant.

Results

OME improves dyslipidemia associated with type 2 diabetes

To test the effect of OME on T2DM, we administered orally *Origanum* in a dose of 20 mg/kg orally for 2 weeks. As seen in Table 2, there was an increase in all tested profiles. Administration of OME induced significant decrease in all dyslipidemia associated parameters (Table 2). OME decreased significantly ($p < 0.05$) the elevation in glucose and insulin levels. Moreover, OME induced significant decrease in cholesterol, TG, LDL, VLDL and an increase in HDL levels and improved cholesterol ratio from 8.07% to 4.5%.

Modulation of epididymal gene expression by OME administration

To explore the molecular mechanisms by which OME improved dyslipidemia in type 2 diabetic rats, expression of adiponectin, leptin, PPAR- γ and LPL were examined. Adiponectin is insulin sensitizing protein secreted from adipose tissue to increase peripheral glucose utilization in liver and muscle. Adiponectin expression was decreased in type 2 diabetic rats and increased in *Origanum* administered rats (Figure 1 a). Next, we tested leptin expression, OME administration to diabetic rats decreased leptin expression (Figure 2b). We examined the expression of some lipid metabolism genes such as PPAR- γ and LPL. OME did not alter PPAR- γ expression (Figure 1.c). LPL expression was decreased in type 2 diabetic rats. OME administration for 2 weeks normalized and increased LPL expression confirming its role as a lipolytic herbal extract (Figure 1d).

Hepatic expression of GLUT-2 and PEPCK expression after Origanum administration

As known, T2DM is characterized by alteration in glucose metabolism. As seen

Table 2. Effect of *Origanum* extract on dyslipidemia induced in type 2 diabetic Wistar rats.

	Insulin resistance	Control	Diabetic + <i>Origanum</i>
Glucose (mg/dL)	178.6 $\pm$ 6.1*	93.3 $\pm$ 3.8	123.3 $\pm$ 32.01 [#]
Insulin (IU/L)	7.3 $\pm$ 0.28*	2.3 $\pm$ 0.4	4.02 $\pm$ 0.15 [#]
Cholesterol (mg/dL)	190.6 $\pm$ 4.4*	118.7 $\pm$ 2.9	145 $\pm$ 12.2 [#]
Triglycerols (mg/dL)	195.3 $\pm$ 10.5*	98.3 $\pm$ 6	150 $\pm$ 13.2 [#]
LDL (mg/dL)	128 $\pm$ 9.6*	64.4 $\pm$ 4.4	84.7 $\pm$ 4.35
VLDL (mg/dL)	38.9 $\pm$ 2.1*	19.6 $\pm$ 2.2	30.3 $\pm$ 1.8
HDL (mg/dL)	23.6 $\pm$ 2.1*	34 $\pm$ 1.01	30.6 $\pm$ 0.9
Cholesterol ratio (TC $\div$ HDL)	8.07%*	3.49%	4.8% [#]

Data are presented as means $\pm$ S.E. S.E for 5 different rats per each group. * $p < 0.05$ Vs control and [#] $p < 0.05$ Vs diabetic rats

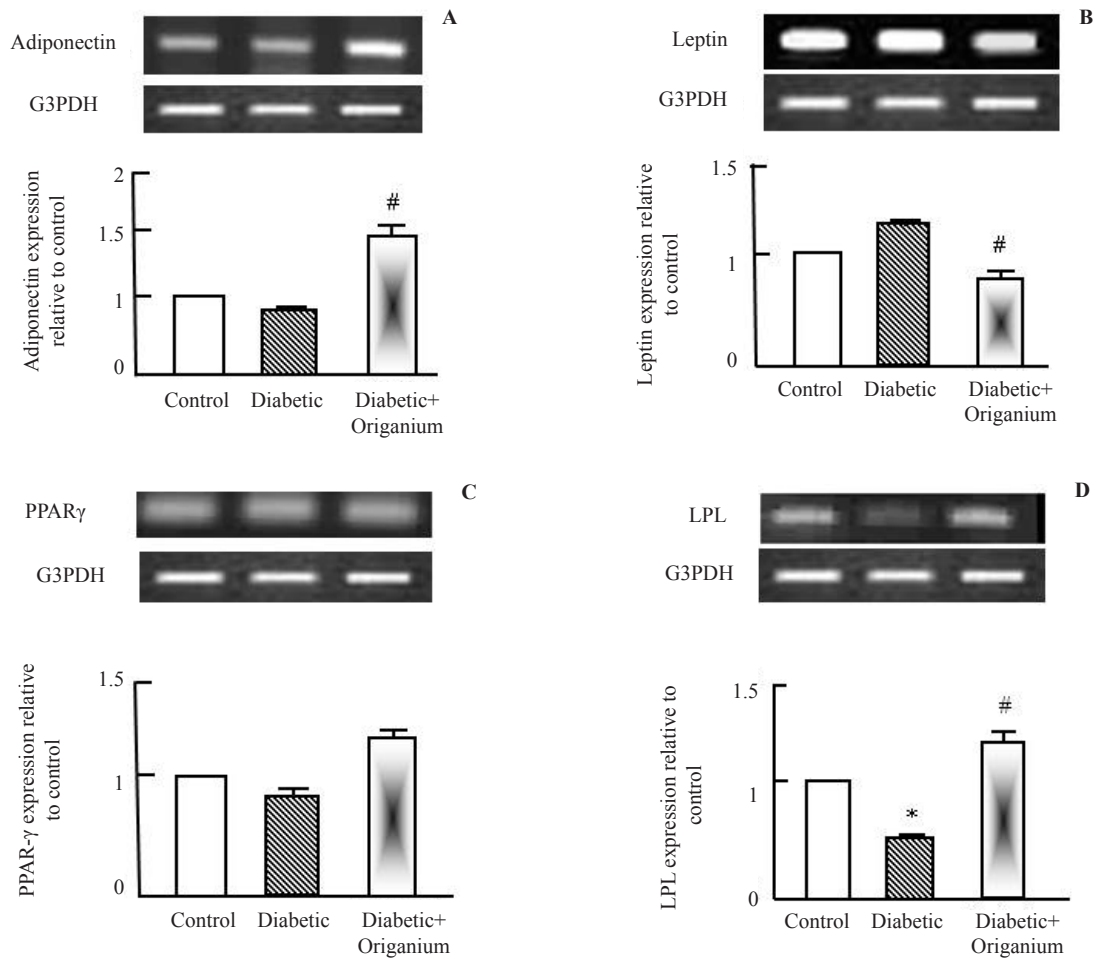

Figure 1. RT-PCR analysis of adiponectin, leptin, PARAR- γ and LPL expression after *Origanum* extract administration to type 2 diabetic Wistar rats for 2 weeks. RNA was extracted and reverse transcribed (2 μ g) and RT-PCR analysis was carried for adiponectin, leptin, PARAR- γ and LPL genes. Densitometric analysis was carried for results from 5 different rats. * $p < 0.05$ Vs control while # $p < 0.05$ Vs diabetic group.

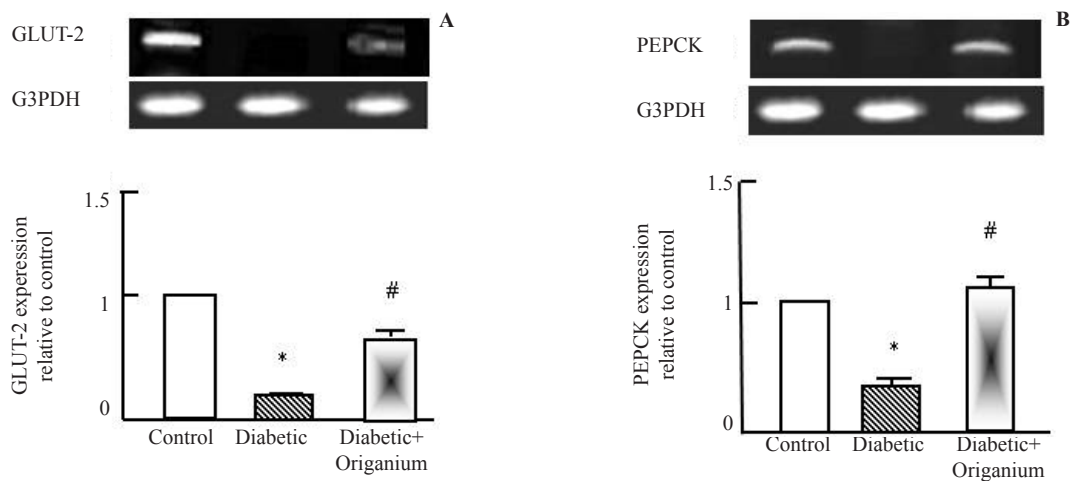

Figure 2. RT-PCR analysis of GLUT-2 and PEPCK expression after *Origanum* extract administration to type 2 diabetic Wistar rats for 2 weeks. RNA was extracted and reverse transcribed (2 μ g) and RT-PCR analysis was carried for adiponectin, leptin, PARAR- γ and LPL genes. Densitometric analysis was carried for results from 5 different rats. * $p < 0.05$ Vs control while # $p < 0.05$ Vs diabetic group.

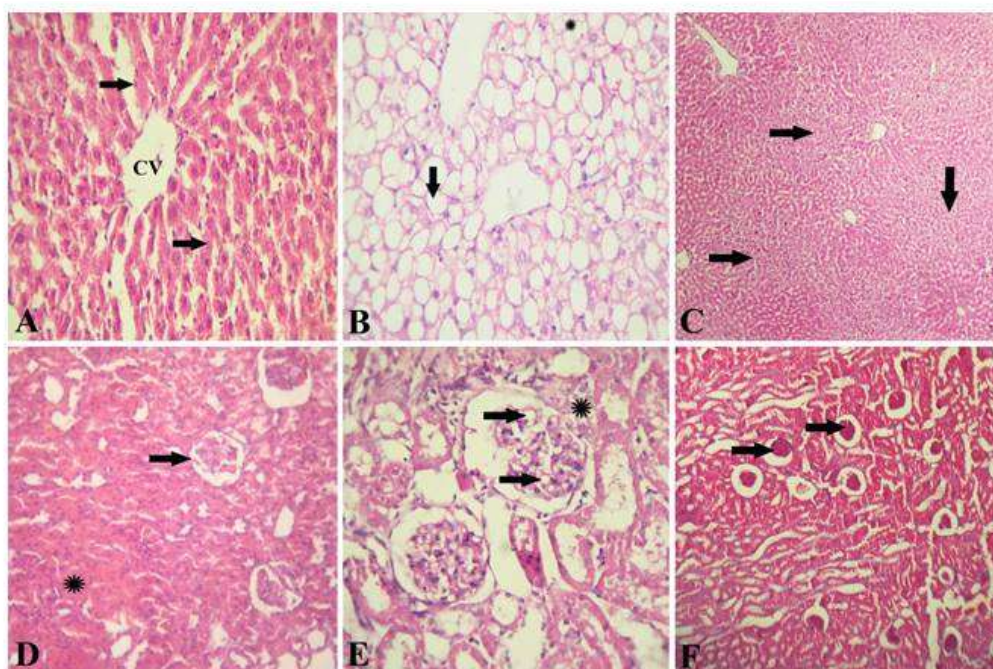

Figure 3. Hepatic and renal histopathology after *Origanum* extract administration. A, Photomicrograph of the liver of healthy control rat stained with H&E showing a normal hepatic architecture represented by hepatic lobule with a thin walled central vein (CV), hepatic cords (arrows) radiating towards the periphery alternating with hepatic sinusoids. (H&E x 300). B, photomicrograph of the liver of diabetic rats stained with H&E showed a signet-ring appearance of hepatocytes due to massive accumulation of fat extensively replacing the hepatic cytoplasm (arrow), or appearing as multiple small fat droplets (*). (H&E x 300). C, photomicrograph of the liver of diabetic rats treated with OM stained with H&E showing restoration of normal hepatic architecture with disappearance of fat droplets from hepatocytes cytoplasm and regeneration of hepatic parenchyma (H&E x 150). D, photomicrograph of the kidney of healthy control rat stained with H&E showed a normal renal architecture represented by normal glomeruli (arrow) and tubules (*). (H&E x 300). E, photomicrograph of the kidney of diabetic rats showing foamy lipid-containing mesangial cells expanding the glomerulus (arrows), the Bowman's capsule is moderately thickened forming synechia (*). (H&E x 1500). F, photomicrograph of the kidney of diabetic rat treated with OM stained with H&E showing restoration of normal renal architecture with disappearance of fat droplets from the glomeruli (arrows) (H&E x 150).

in Figure 2 a and b, diabetes induced down-regulation in glucose transporter-2 (GLUT-2) and phosphoenol pyruvate carboxykinase (PEPCK). Administration of OME induced significant normalization in GLUT-2 and PEPCK expression.

Hepatic and renal histopathological findings

The liver of healthy control rat showed normal hepatic architecture that represented by hepatic lobule with a thin wall central vein (CV), hepatic cords radiation toward the periphery alternated with hepatic sinusoids (Figure 3a). The liver of diabetic rats showed a signet ring appearance of hepatocytes due to massive accumulation of fat, extensively replacing the hepatic cytoplasm or appearing as multiple small fat droplets (Figure 3b). The liver of diabetic rats given OME showed restoration of normal hepatic architecture with disappearance

of fat droplets from hepatocytes cytoplasm and regeneration of hepatic parenchyma (Figure 3c). The kidney of healthy control rat showed a normal renal architecture represented by normal glomeruli and tubules (Figure 3d). Kidney of diabetic rats showed foamy lipid-containing mesangial cells expanding the glomerulus, the Bowman's capsule is moderately thickened forming synechia (Figure 3e). The kidney of diabetic rats given OME showed restoration of normal renal architecture with disappearance of fat droplets from the glomeruli (Figure 3f).

Discussion

In this study, we identified the recovery effects of OME on alterations induced during insulin resistance. OME normalized the changes occurred in T2DM and improved the expression of genes related to glucose metabolism

(adiponectin and GLUT-2), also it normalized PEPCK expression. In addition, we demonstrated that OME induced restoration of normal hepatic and renal architecture with decrease in hepatic lipid accumulation. In fact, marketed preparations of oral hypoglycemic agents exhibit several side effects. Thus, there is a need for more effective and safe oral anti-hyperglycemic agents without any adverse effect, particularly those that normalize both insulin and glucose levels. Therefore, we used *Origanum* to examine its role in T2DM treatment.

Glycogen is the primary intracellular storable form of glucose and its level in various tissues especially skeletal muscle are a direct reflection of insulin activity as insulin promotes intracellular glycogen deposition by stimulating glycogen synthase and inhibiting glycogen phosphorylase (36). Moreover, thiazolidinediones, selective ligands for PPAR- γ , are critical for adipogenesis and act as insulin sensitizers, and regulates the transcription of its target genes such as aP2, LPL, leptin and fatty acid synthase (36, 37). Although the biologically relevant endogenous PPAR γ ligands are unknown, exogenous ligands for PPAR γ including free fatty acids (FFAs), prostanoids and the synthetic high-affinity anti-diabetic agents are well established. Plasma FFAs, elevated in obesity, can activate PPAR γ through direct interaction with the ligand-binding domain of this receptor (38). Our findings reported that OME partially affect PPAR- γ expression and its action is dependent on lipolysis through its action on LPL expression but not on lipogenesis. Insulin integrates hepatic carbohydrate metabolism by increasing the biosynthesis of enzymes of glycolysis, glycogenesis, and pentose oxidative pathway; and by inhibiting gluconeogenesis (36). However, in our study because of insulin resistance and hyperinsulinemia, cells are not able to consume glucose under the effect of insulin but cells increased its internal gluconeogenesis under effect of *Origanum*. So, the normalization of PEPCK found in our study is a compensatory mechanism for hepatocytes to synthesize its internal energy source. Parallel with PK and PEPCK, is the pattern of GLUT2 expression. GLUT2 is a trans-membrane carrier protein that enables passive glucose movement across cell membranes. It is the main transporter

for glucose between liver and blood and for renal glucose reabsorption (39). GLUT-2 expression is decreased in type 2 diabetic rats and administration of OME partially normalized it to improve hepatic glucose utilization.

Under the effect of *Origanum*, alterations in hepatic and renal cell function occurred as explained in histopathological findings and its administration normalized the expression of some genes related to carbohydrate and lipid metabolism such as adiponectin, GLUT-2 and LPL. Similar findings were reported for other herbal medications and drugs such as cinnamon and amylin (40, 41). This lowering effect of *Origanum* on triglycerides may be due to its action on fatty acids synthase activity in hepatocytes (42). It is well known that incidence of type 2 diabetes is accompanied by reduction in the activity and amount of several key enzymes as glucokinase, phosphofructokinase, and pyruvate kinase (43). Therefore, impairment in peripheral glucose utilization in type 2 diabetes and augmented cellular hepatic glucose production from gluconeogenesis occurred and that is in agreement with our findings. The glucose and insulin lowering effect of *Origanum* extract may be due to alteration of genes related to hepatic glucose production (44) and/or stimulation of glucose utilization by peripheral tissues by stimulating the expression of adiponectin and GLUT-2 in liver and peripheral tissues (40, 45). In addition, treatment of type 2 diabetes associated with insulin resistance by *Origanum* and normalization of blood glucose levels may be results from restoration of normal insulin sensitivity (23, 46).

As known, *origanum* leaves are currently used for the treatment of both type 1 and type 2 diabetes mellitus (23, 35, 44). The dose of *Origanum* used (20 mg/kg) is effective and the duration of treatment (2 weeks) were sufficient to normalize blood glucose levels in severely diabetic rats. After repeated oral administration, the glucose lowering activity of aqueous *Origanum* extract (20 mg/kg) was comparable to metformin treatment (45). We can report that the anti-hyperglycaemic effect of *Origanum* is very potent and cumulative. In addition, the plant extract could acts as an inhibitor of renal tubular glucose reabsorption (47). The

main known constituents of *Origanum* have been demonstrated to be volatile compounds such as linalool, alcohols, phenols and terpenes (48, 49). *Oregano* oils include carvacrol and thymol, are used as a dietary Special issue for combating infections and relieving digestive and skin-related problems (50). All potentially act as antibacterial and antioxidants (51, 52). Additionally, flavonoids and/or polyphenols are active principles in many medicinal plants and natural products, and have beneficial effects for human health (53). These natural compounds could act separately or synergistically to cause the hypoglycemic effect of *Origanum*. So our findings support the concept of *Origanum* usage for treatment of diabetes.

Conclusion

In conclusion, *Origanum* extract is a useful herbal medication for treatment of type 2 diabetes. Moreover, *Origanum* improves insulin resistance and regulates gene expression of lipid and carbohydrate metabolism together with restoration of normal of hepatic and renal tissues architectures.

References

- (1) Trayhurn P and Beattie H. Physiological role of adipose tissue: White adipose tissue as an endocrine and secretory organ. *The Proceedings of the Nutrition Society*, (2001) 60: 329-339.
- (2) Yki-Jarvinen H. Pathogenesis of non-insulin-dependent diabetes mellitus. *Lancet* (1994) 343: 91-95.
- (3) Henriksen EJ, Teachey MK, Lindborg KA, Diehl CJ and Beneze AN. The high-fat-fed lean Zucker rat: a spontaneous isocaloric model of fat-induced insulin resistance associated with muscle GSK-3 overactivity. *Am. J. Physiol. Reg. Integr. Comp. Physiol.* (2008) 294:1813-1821.
- (4) McAuley K and Mann J. Nutritional determinants of insulin resistance. *J. Lipid Res.* (2006) 47:1668-1676.
- (5) Buettner R, Parhofer KG, Woenckhaus M, Wrede CE, Kunz-Schughart LA, Scholmerich J and Bollheimer LC. Defining high-fat-diet rat models: metabolic and molecular effects of different fat types. *J. Mol. Endocrinol.* (2006) 36: 485-501.
- (6) Srinivasan KB, Viswanad L, Asrat C, Kaul L and Ramarao P. Combination of high-fat diet-fed and low-dose streptozotocin-treated rat: a model for type 2 diabetes and pharmacological screening. *Pharmacol. Res.* (2005) 52: 313-320.
- (7) Asashina M, Sato M and Imaizumi K. Genetic analysis of diet induced hypercholesterolemia in exogenously hypercholesterolemic (ExHC) rats. *J. Lipid Res.* (2005) 46: 2289-2294.
- (8) Matos SL, Paula H, Pedrosa ML, Santos RC, Oliveira EL, Chianca DA and Silva ME. Dietary models for inducing hypercholesterolemia in rats. *Brazilian Arch. Biol. Technol.* (2005) 48: 203-209.
- (9) Beltowski J. Adiponectin and resistin-new hormones of white adipose tissue. *Med. Sci. Mon.* (2003) 9: RA55-RA61.
- (10) Friedman JM. Obesity in the new millennium. *Nature* (2000) 404: 632-634.
- (11) Hotamisligil GS. The role of TNF and TNF receptors in obesity and insulin resistance. *J. Intern. Med.* (1999) 245: 621-625.
- (12) Shimomura I, Funahashi T, Takahashi M, Maeda K, Kotani K, Nakamura T, Yamashita S, Miura M, Fukuda Y, Takemura K, Tokunaga K and Matsuzawa Y. Enhanced expression of PAI-1 in visceral fat: possible contributor to vascular disease in obesity. *Nature Med.* (1996) 2: 800-803.
- (13) Shulman GI. Cellular mechanisms of insulin resistance. *J. Clin. Invest.* (2000) 106: 171-176.
- (14) Steppan CM, Bailey ST, Bhat S, Brown EJ, Banerjee RR, Wright CM, Patel HR, Ahima RS and Lazar MA. The hormone resistin links obesity to diabetes. *Nature* (2001) 409: 307-312.
- (15) Kwon H and Pessin JE. Adipokines mediate inflammation and insulin resistance. *Front. Endocrinol.* (2013) 4: 1-11.
- (16) Gerich JE. The genetic basis of type 2 diabetes mellitus: Impaired insulin secretion versus impaired insulin sensitivity. *Endocr. Rev.* (1998) 19: 491-503.
- (17) Ginsberg HN. Lipoprotein metabolism and its relation to atherosclerosis. *Med. Clin. North America* (1994) 78: 1-20.
- (18) Magi E and Sahk M. Use of herbal medicine principle in local conditions. *Agraarteadus* (2003)14: 172-178.
- (19) EL-Ashmawy IM, EL-Nahas AF and Salama OM. Protective effect of volatile oil, alcoholic and aqueous extract of *Origanum majorana* on lead acetate toxicity in mice. *Basic Clin. Pharmacol. Toxicol.* (2005) 97: 238-243.
- (20) Dadalioglu I and Evrendilek GA. Chemical compositions and antibacterial effects of essential oils of Turkish oregano (*Origanum minutiflorum*), bay laurel (*Laurus nobilis*), Spanish lavender (*Lavandula stoechas* L.), and fennel (*Foeniculum vulgare*) on Common Foodborne Pathogens. *J. Agri. Food Chem.* (2004) 52: 8255-8260.
- (21) Giordani R, Regli P, Kaloustian J, Mikail C, Abou L and Portugal H. Antifungal effect of various essential oils against *Candida albicans*. Potentiation of antifungal action of amphotericin B by essential oil from *Thymus vulgaris*. *Photother. Res.* (2004) 18: 990-995.
- (22) Bozin B, Mimica-Dukic N, Simin N and Anackov G. Characterization of the volatile composition of essential oils of some lamiaceae spices and the antimicrobial and antioxidant activities of the entire oils. *J. Agri. Food Chem.* (2006) 54: 1822-1828.

- (23) Lemhadri A, Zeggwagh NA, Maghrani M, Jouad H and Eddouk M. Anti hyperglycaemic activity of aqueous extract of *Origanum vulgare* growing wild in Tafila region. *J. Ethnopharmacol.* (2004) 92: 251-256.
- (24) Kelm MA, Nair MG and Strasburg GM. Antioxidant and cyclooxygenase inhibitory phenolic compounds from *Ocimum sanctum* Linn. *Phytomedicine* (2000) 7: 7-13.
- (25) Sikander M, Malik S, Parveen K, Ahmad M, Yadav D, Hafeez ZB and Bansal M. Hepatoprotective effect of *Origanum vulgare* in Wistar rats against carbon tetrachloride-induced hepatotoxicity. *Protoplasma* (2013) 250: 483-493.
- (26) Sivropoulou A, Papanikolaou E, Nikolaou C, Kokkini S, Lanaras T and Arsenakis M. Antimicrobial and cytotoxic activities of *Origanum*'s essential oils. *J. Agri. Food Chem.* (1996) 44: 1202-1205.
- (27) Koukoulitsa C, Karioti A, Bergonzi C, Pescitelli G, Bari LD and Skaltsa H. Polar constituents from the aerial parts of *Origanum vulgare* L. *Ssp. hirtum* growing wild in Greece. *J. Agri. Food Chem.* (2006) 54: 5388-5392.
- (28) Sahin F, Gulluce M, Daferera D, Sokmen A, Polissiu M, Agar G and Ozer H. Biological activities of the essential oils and methanol extract of *Origanum vulgare* ssp. *vulgare* in the Eastern Antolia region of Turkey. *Food Control* (2004) 15: 549-557.
- (29) Ertas ON, Guler T, Ciftci M, Dalkilic B and Simsek UG. The effect of an essential oil mix derived from oregano, clove and anise on broiler performance. *Inter. J. Poultry Sci.* (2005) 49: 879-884
- (30) Viuda-martos M, Ruiz-Navajas Y, Fernandez-Lopez J and Angel Peraz-Alvarez J. Antibacterial activity of different essential oils obtained from species widely used in Mediterranean diet. *Inter. J. Food Sci. Technol.* (2008) 43: 526-531.
- (31) Goun E, Cunningham G, Solodnikov S, Krasnykh O and Miles H. Antithrombin activity of some constituents from *Origanum vulgare*. *Fitoter* (2002) 73: 692-694.
- (32) Lozano C, Arcila C, Loarca-Pina G, Lecona-Urbe S and Gonzalez de Mejia E. Oregano: properties, composition and biological activity. *Arch. Latinoam. Nutr.* (2004) 54: 100-111.
- (33) Cosge B, Turker A, Ipek I and Gurbuz B. Chemical compositions and antibacterial activities of the essential oils from aerial parts and corollas of *Origanum acutidens* (Hand.-Mazz.) Ietswaart, an endemic species to Turkey. *Molecules* (2009) 14: 1702-1712.
- (34) Benavides V, D'Arrigo G and Pino J. Effects of aqueous extract of *Origanum vulgare* L. (*Lamiaceae*) on the preimplantational mouse embryos. *Rev. Peru. Biol.* (2010) 17: 381-384.
- (35) Mohamed NA and Nassier OA. The Antihyperglycaemic Effect of the Aqueous Extract of *Origanum vulgare* Leaves in Streptozotocin-Induced Diabetic Rats. *Jordan J. Biol. Sci.* (2013) 6: 31-38.
- (36) Ezhumalai M, Radhiga T and Pugalendi KV. Antihyperglycemic effect of carvacrol in combination with rosiglitazone in high fat diet induced type 2 diabetic C57BL/6J mice. *Mol. Cell. Biochem.* (2014) 385: 23-31.
- (37) Tzamelis I, Fang H, Ollero M, Shi H, Hamm JK, Kievit P, Hollenberg AN and Flier JS. Regulated production of a peroxisome proliferator-activated receptor-gamma ligand during an early phase of adipocyte differentiation in 3T3-L1 adipocytes. *J. Biol. Chem.* (2004) 279: 36093-102.
- (38) Boden G. Obesity and free fatty acids. *Endocrinol. Metab. Clin. North Am.* (2008) 37: 635-646, viii-ix.
- (39) Freitas HS, Schaan BD, Seraphim PM, Nunes MT and Machado UF. Acute and short-term insulin induced molecular adaptations of GLUT2 gene expression in the renal cortex of diabetic rats. *Mol. Cell. Endocrinol.* (2005) 237: 49-57.
- (40) Soliman MM, Attia HF, El-Shazly SA and Saleh OM. Biomedical effects of *cinnamon* extract on obesity and diabetes relevance in Wistar rats. *Am. J. Biochem. Mol. Biol.* (2012) 2: 133-145.
- (41) Soliman MM and Ibrahim ZS. Biochemical alterations induced by amylin in Wistar rats. *Am. J. Pharmacol. Toxicol.* (2013) 8: 64-72.
- (42) Fiordaliso M, Kok N, Goethals F, Deboyser D, Roberfroid M and Deelzenne N. Dietary oligofructose lowers triglycerides. Phospholipids and cholesterol in serum and very low-density lipoproteins on rats. *Lipids* (1995) 30: 163-167.
- (43) Hikino H, Kobayashi M, Suzuki Y and Konno C. Mechanisms of hypoglycemic activity of aconitan A, a glycan from *Aconitum carmichaeli* roots. *J. Ethnopharmacol.* (1989) 25: 295-304.
- (44) Eddouks M, Jouad H, Maghrani M, Lemhadri A and Burcelin R. Inhibition of endogenous glucose production accounts for hypoglycaemic effect of *Spergularia purpurea* in diabetic mice. *Phytomedicine* (2003) 10: 594-599.
- (45) Ismail TA, Soliman MM and Shima TA. Adiponectin regulation in type 2 diabetic rats: effects of insulin, metformin and dexamethasone. *Am. J. Pharmacol. Toxicol.* (2013) 8: 197-208.
- (46) Burcelin R, Eddouks M, Maury J, Kande J, Assan R and Girard J. Excessive glucose production, rather than insulin resistance, accounts for hyperglycaemia in recent onset streptozotocin diabetic rats. *Diabetologia* (1995) 38: 283-290.
- (47) Maghrani M, Lemhadri A, Jouad H, Michel JB and Eddouks M. Effect of the desert plant *Retama raetam* on glycaemia in normal and streptozotocin-induced diabetic rats. *J. Ethnopharmacol.* (2003) 87: 21-25.
- (48) Garcia, M.A and J. Sanz. Analysis of *origanum vulgare* volatiles by direct thermal desorption coupled to gas chromatography-mass spectrometry. *J. Chromatogr. A* (2001) 918: 189-194.
- (49) Mockute D, Bernotiene G and Judzentiene A. The essential oil of *Origanum vulgare* L. ssp. *vulgare* growing wild in vilnius district (Lithuania). *Phytochemistry* (2001) 57: 65-69.
- (50) Giannenas I, Florou-Paneri P, Papazahariadou M,

- Christaki E, Botsoglou NA, and Spais AB. Effect of dietary supplementation with oregano essential oil on performance of broilers after experimental infection with *Eimeria tenella*. *Arch. Tierernähr.* (2003) 57: 99-106.
- (51) Harpaz S, Glatman L, Drabkin V and Gelman A. Effects of herbal essential oils used to extend the shelf life of freshwater-reared Asian sea fish (*Lates calcarifer*). *J. Food Prot.* (2003) 66: 410-417.
- (52) Burt SA and Reinders RD. Anti-bacterial activity of selected plant essential oils against *Escherichia coli* O157:H7. *Lett. Appl. Microbiol.* (2003) 36: 162-167.
- (53) Wollenweber E. Occurrence of flavonoid aglycones in medicinal plants. *Prog. Clin. Biol. Res.* (1988) 280: 45-55.
-
- This article is available online at <http://www.ijpr.ir>
-